# Muscles Lab Learning Objectives



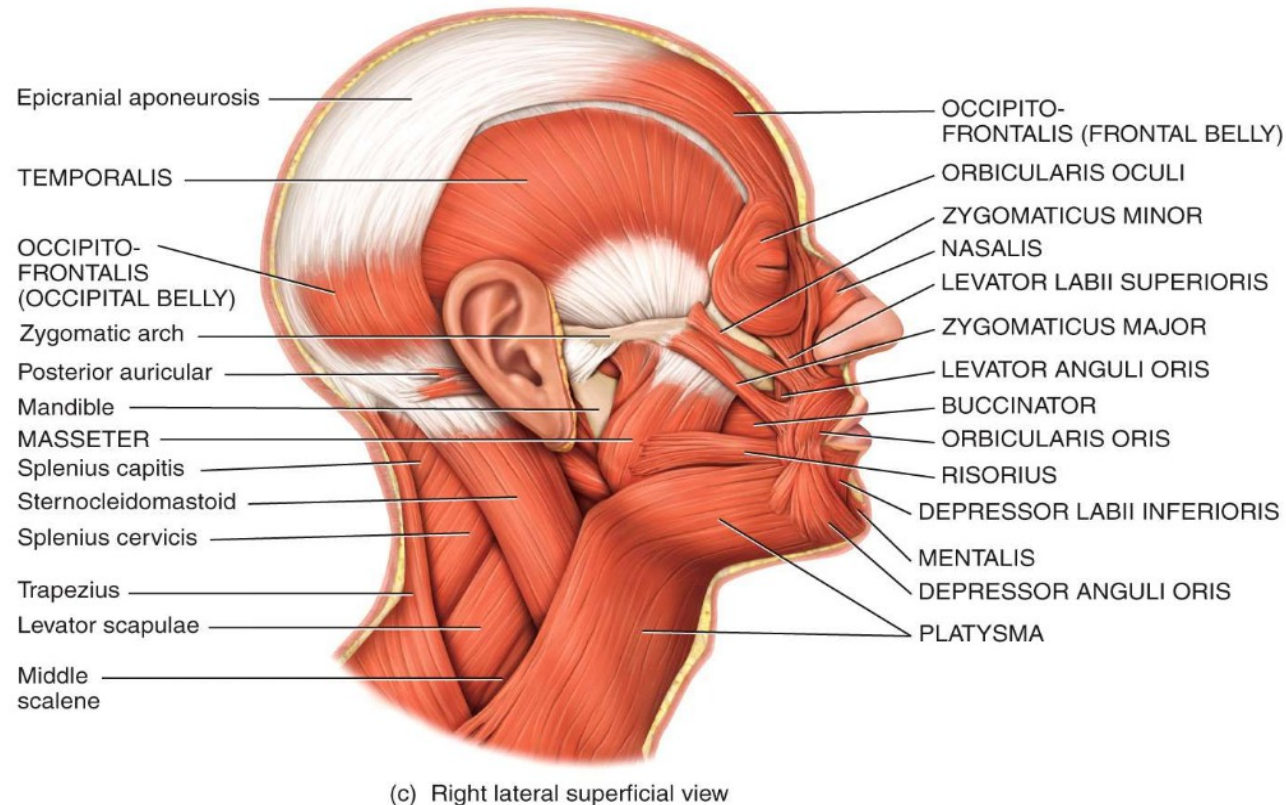

The titles to these power-point slides correspond to the title blocks on the lab learning objective handout. Muscles with a “red dot” are muscle lab learning objectives.

# Muscles of the Face and Neck



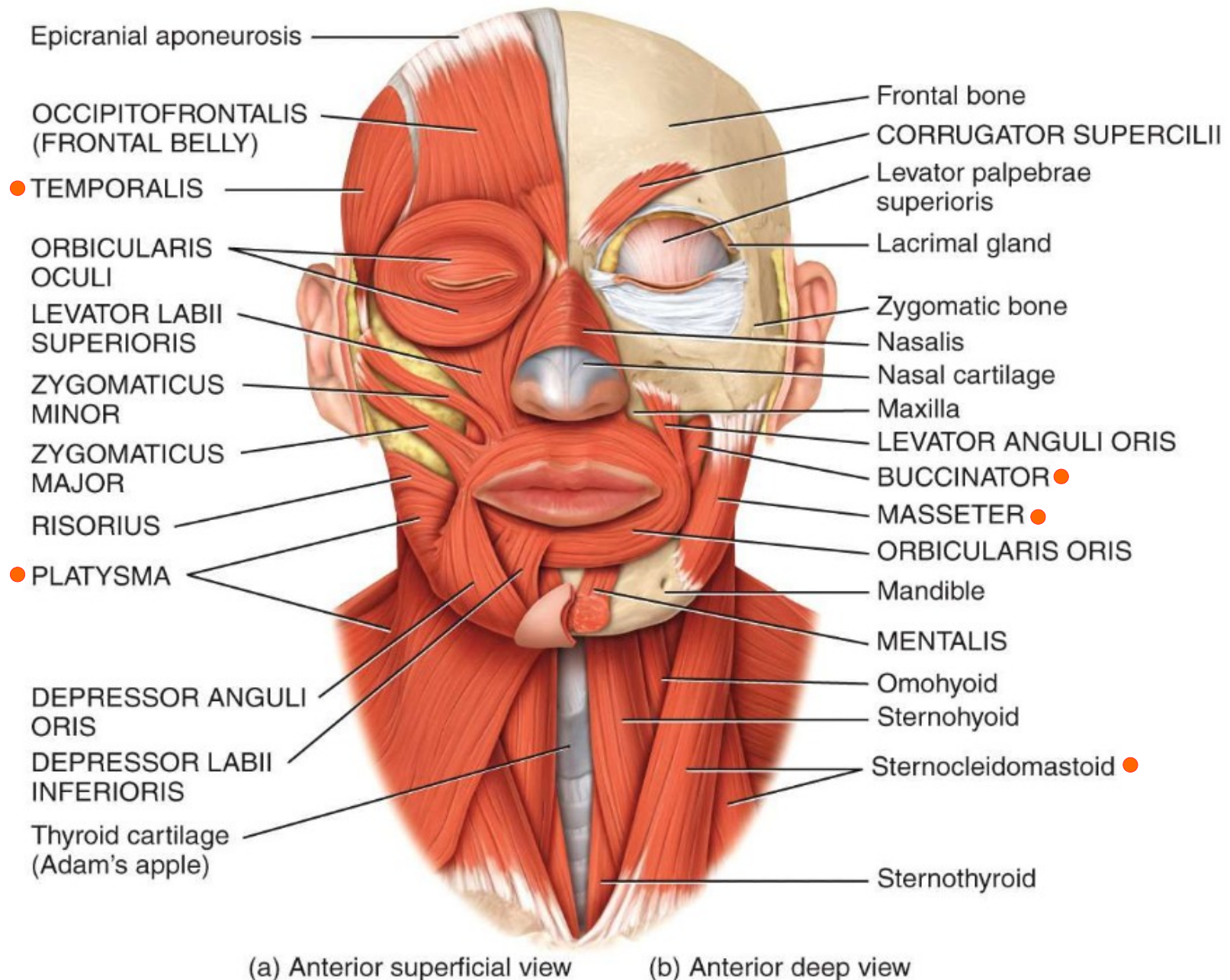

# Muscles of the Face and Neck



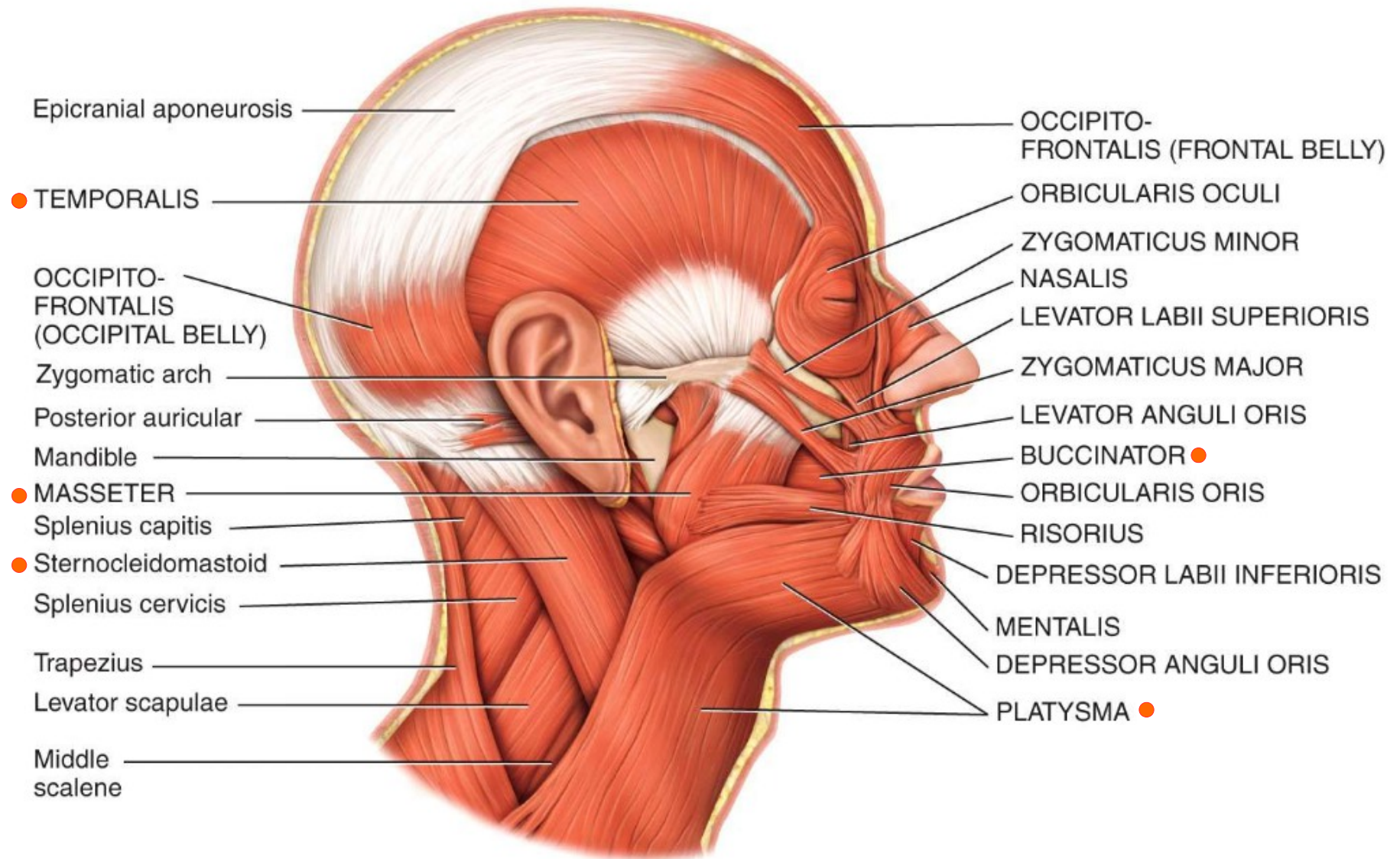

(c) Right lateral superficial view

# Muscles of the Chest and Back

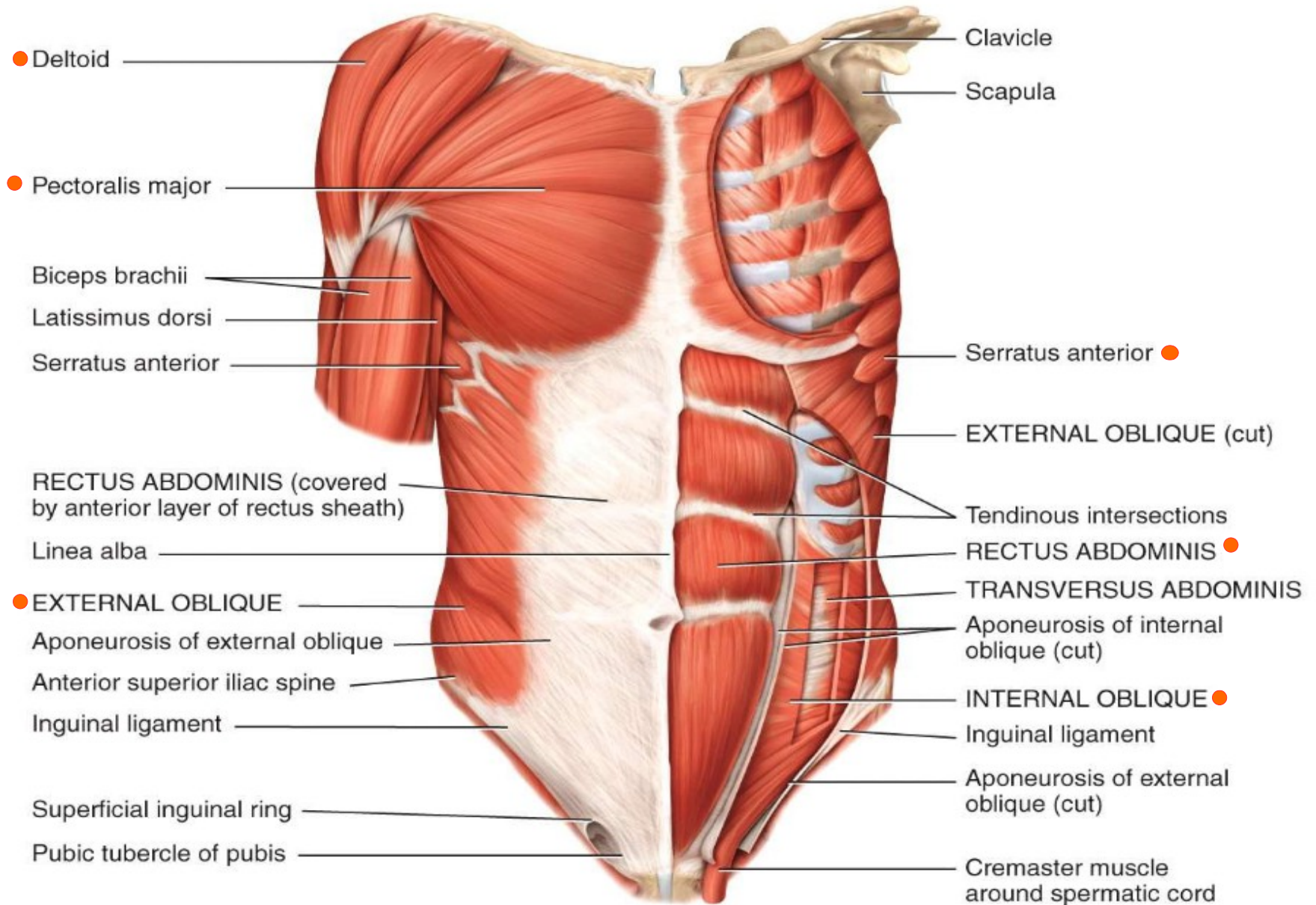

(a) Anterior superficial view

(b) Anterior deep view



# Muscles of the Chest and Back



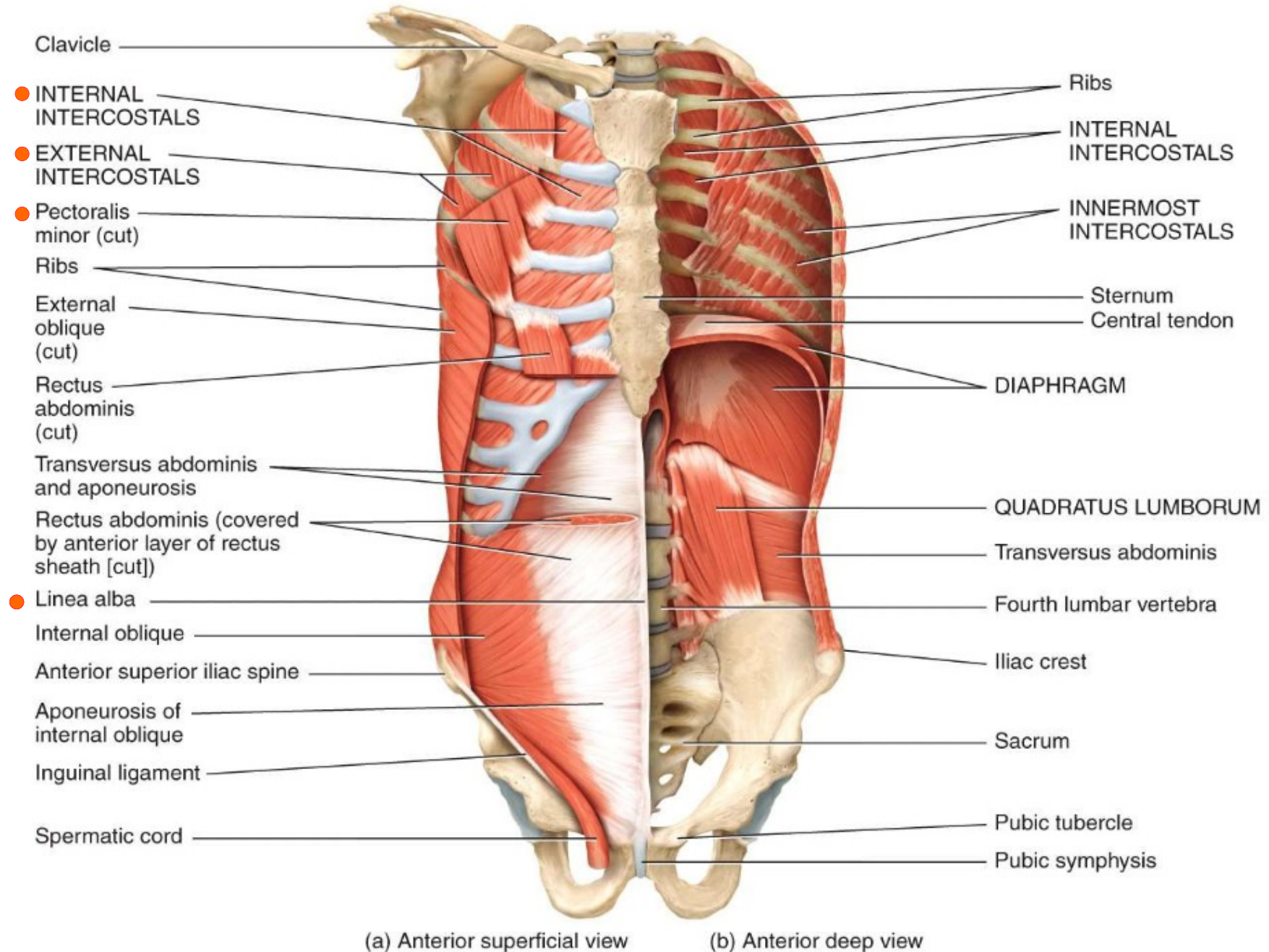

# Muscles of the Chest and Back

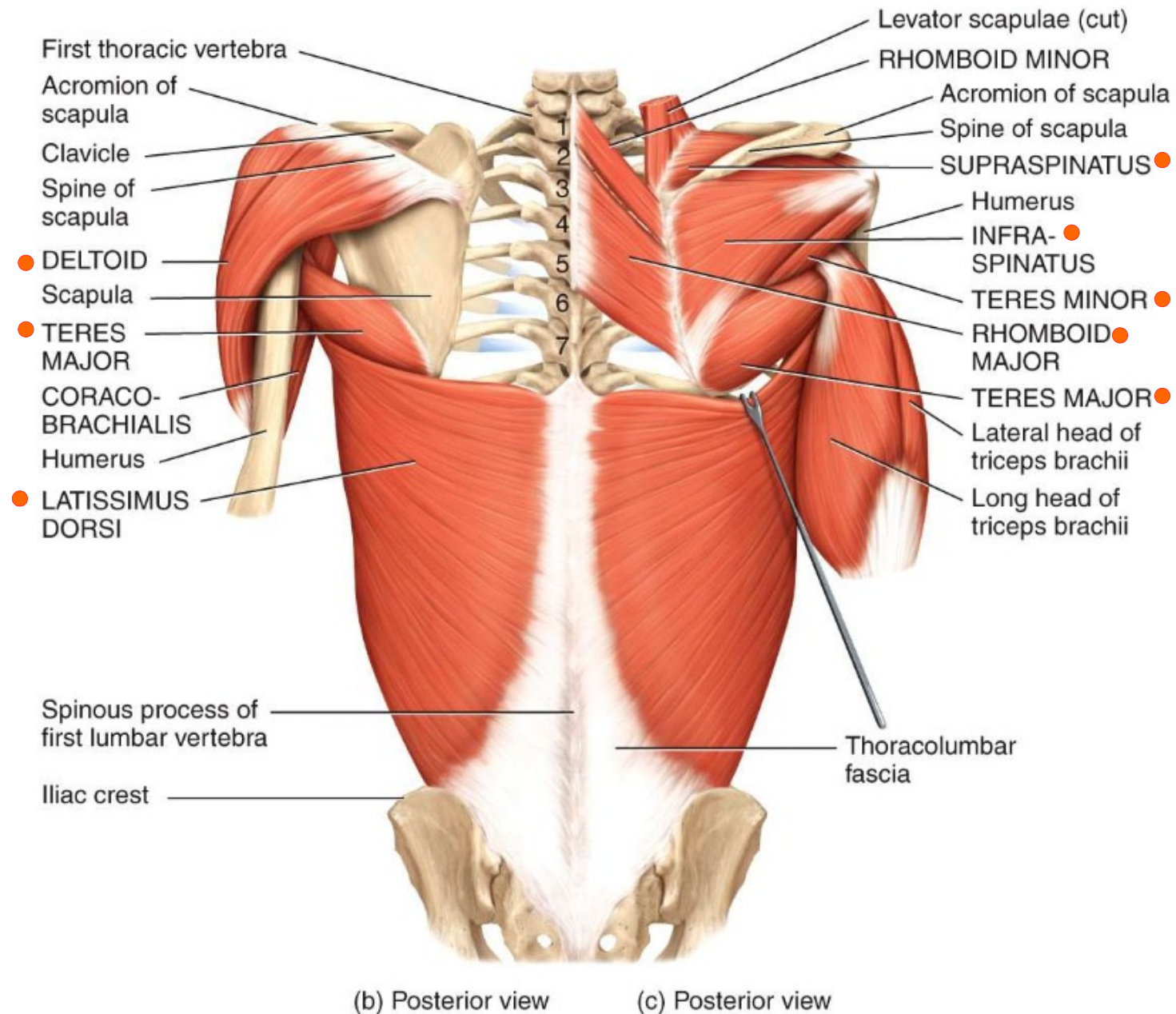

# Muscles of the Chest and Back



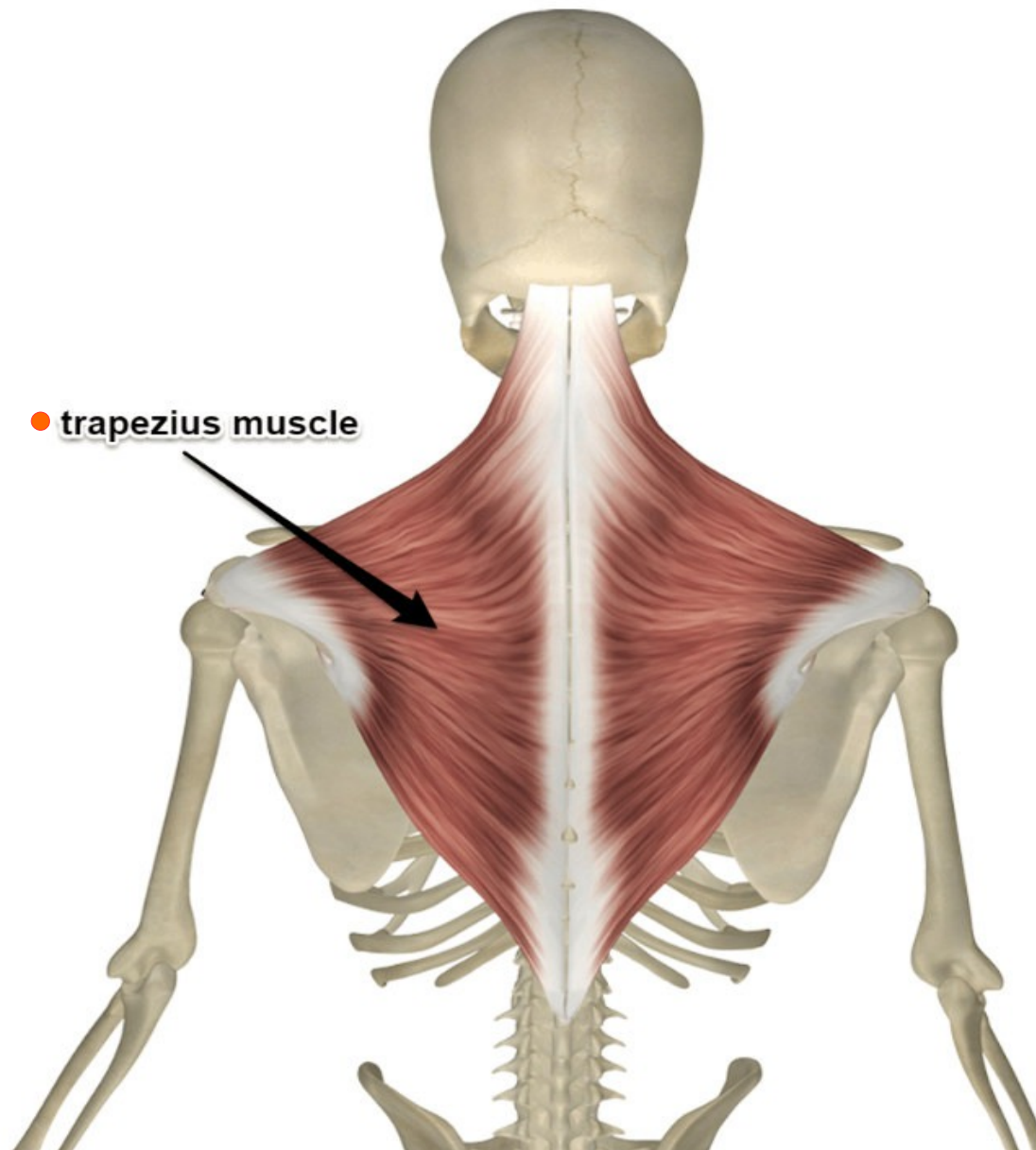

# Muscles of the Chest and Back

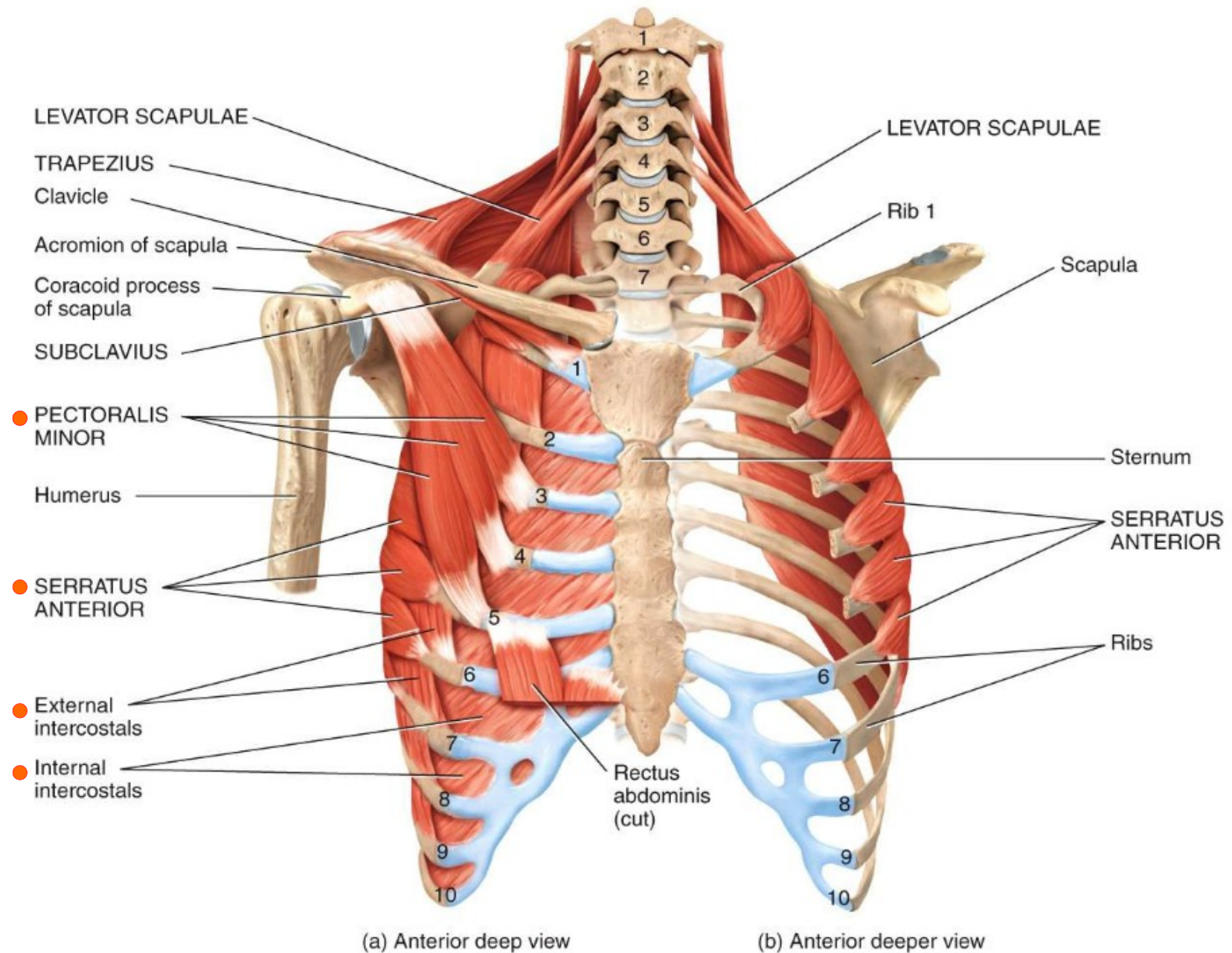

# Muscles of the Chest and Back

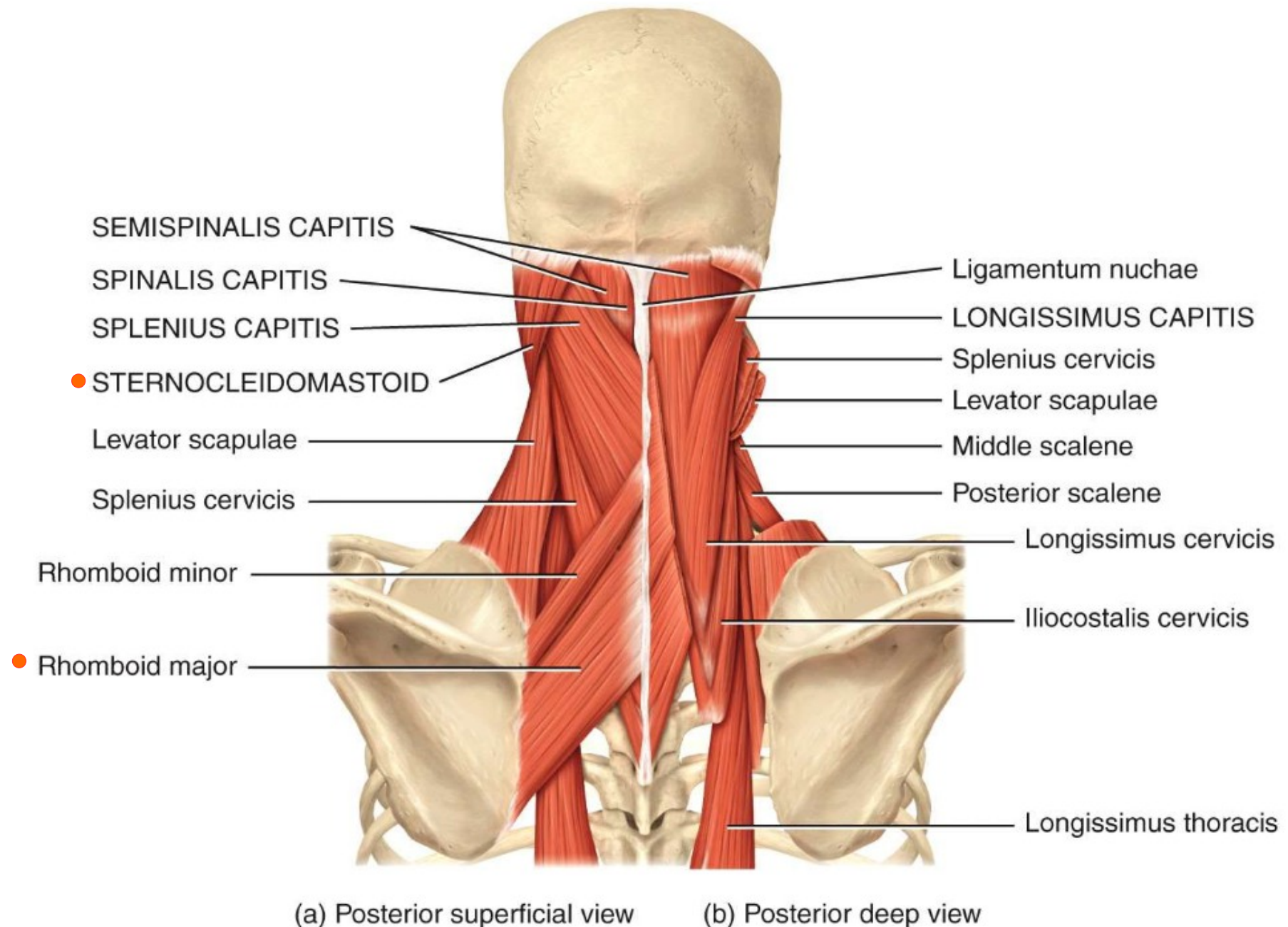

# Muscles of the Shoulder



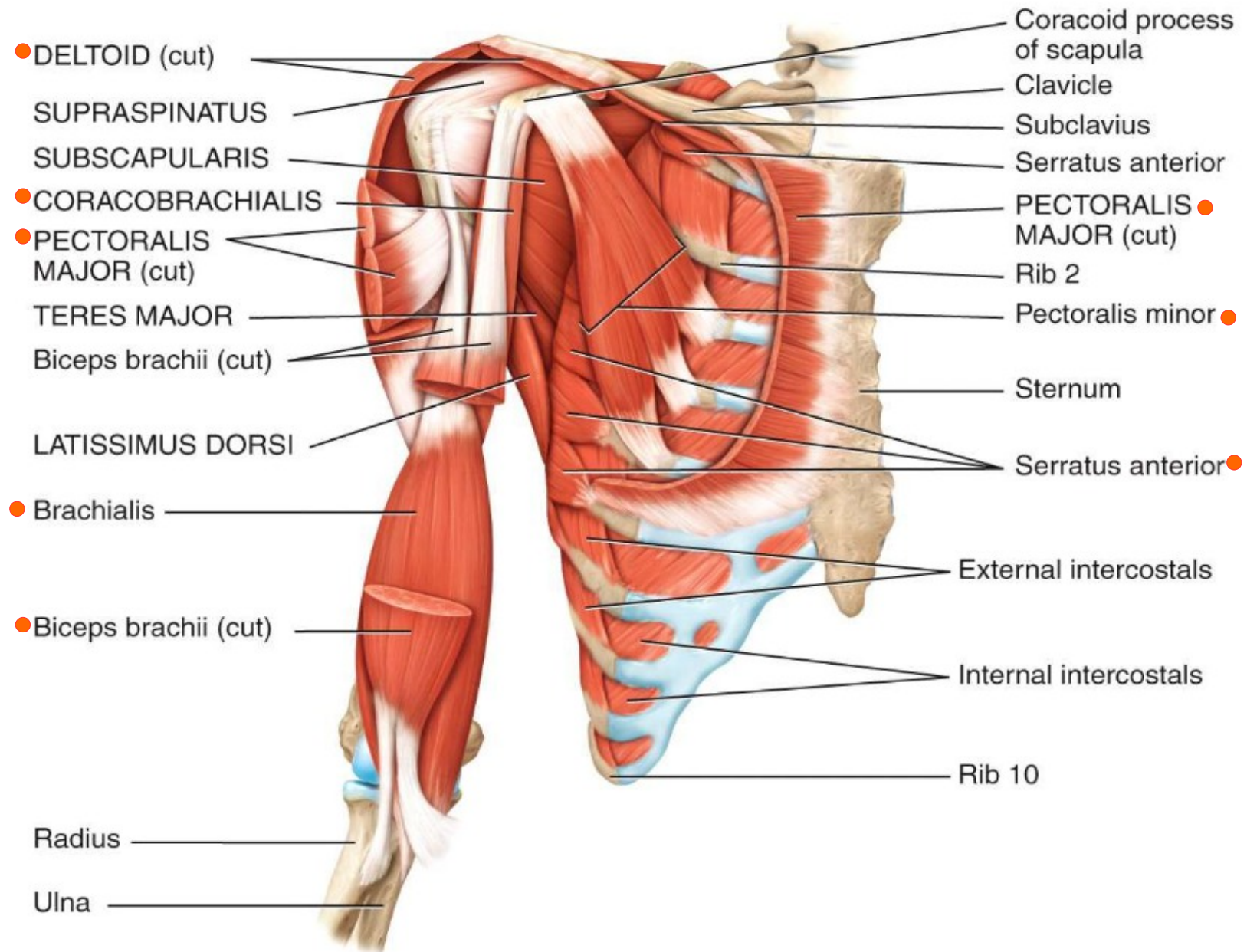

(a) Anterior deep view

# Muscles of the Shoulder

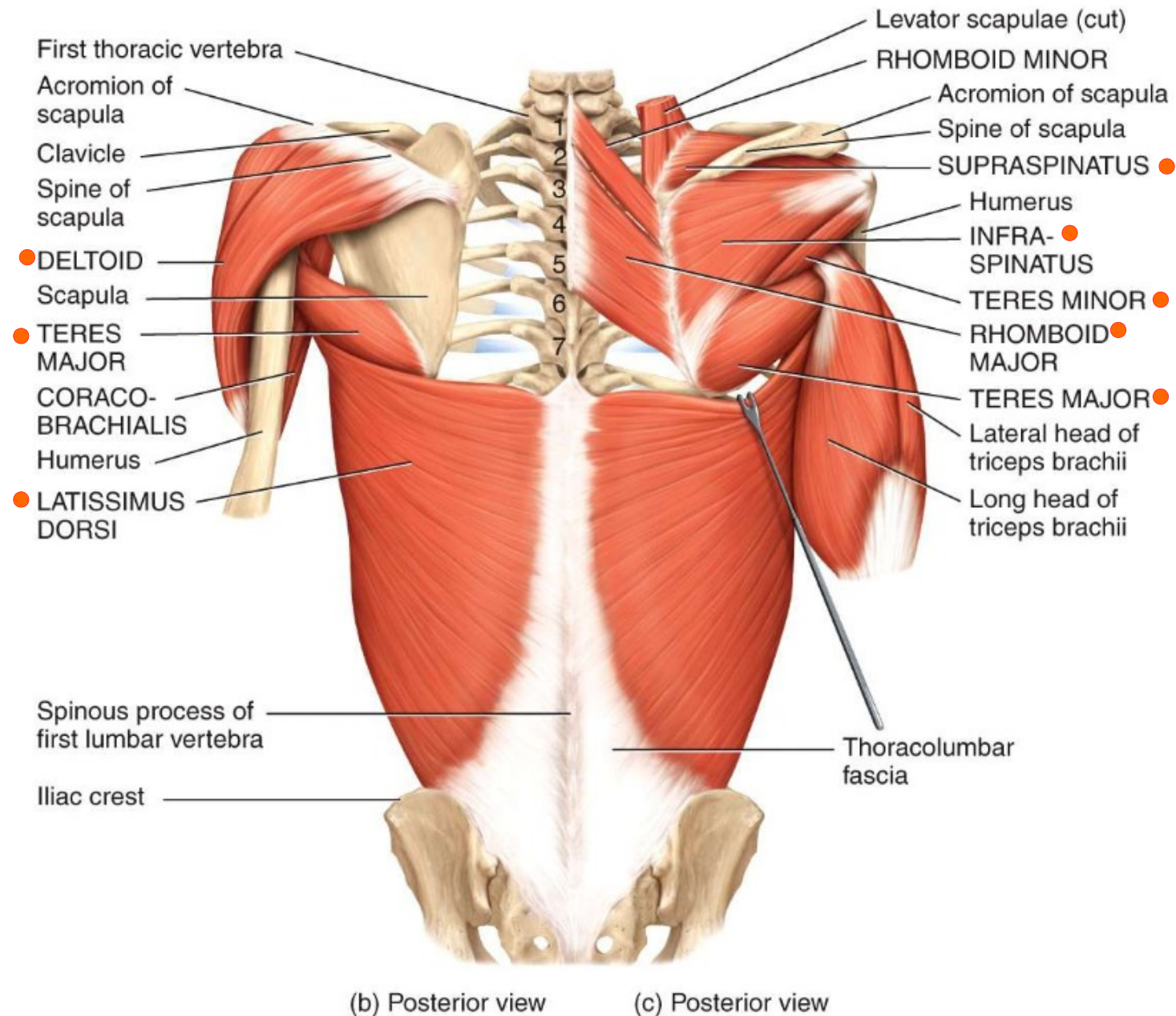

# Muscles of the Shoulder

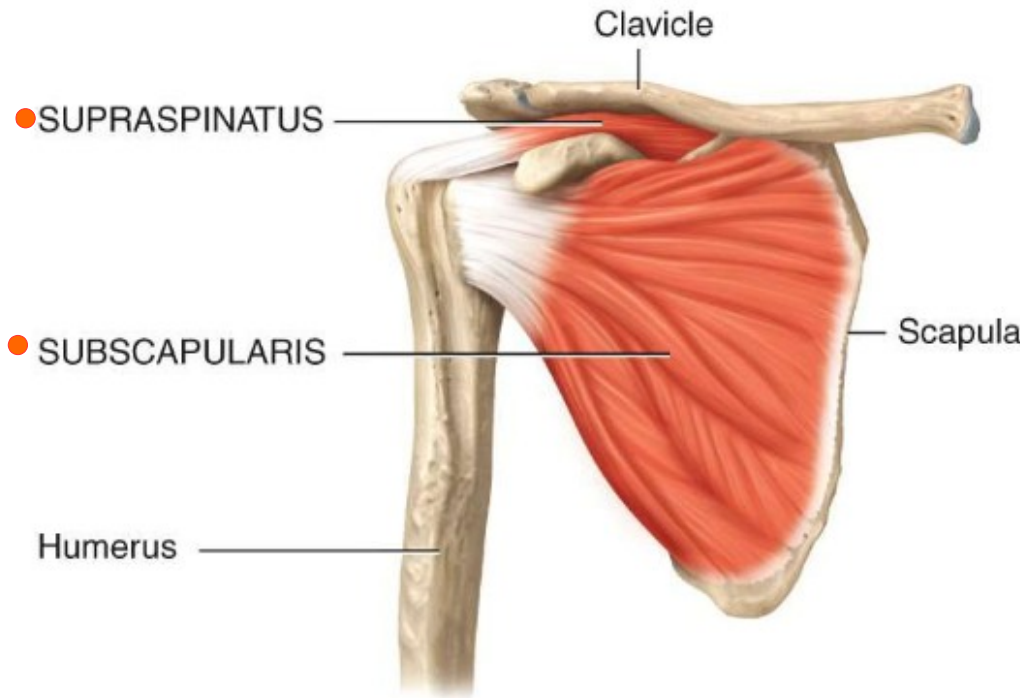

(d) Anterior deep view

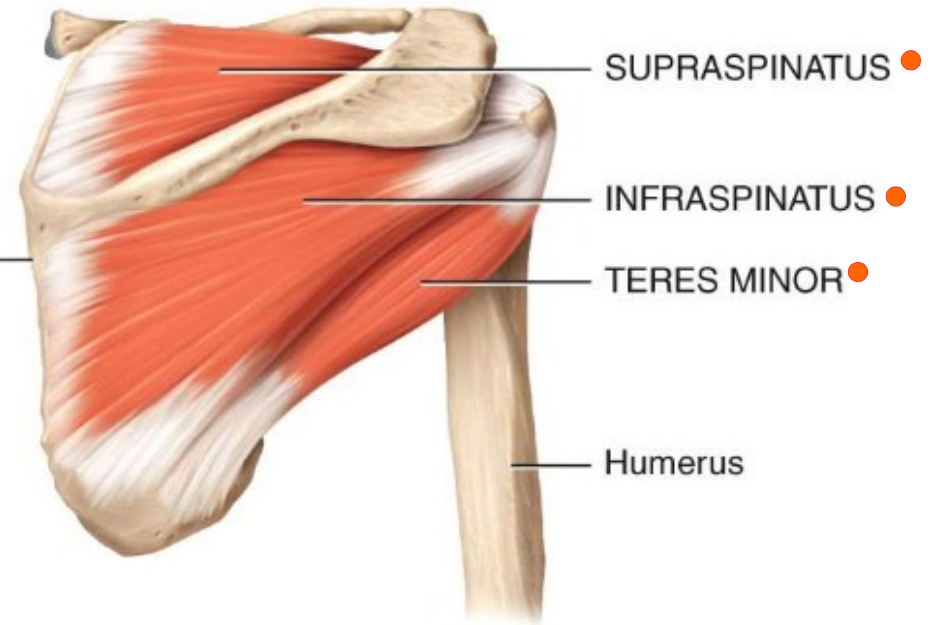

(e) Posterior deep view

# Muscles of the Upper Limb



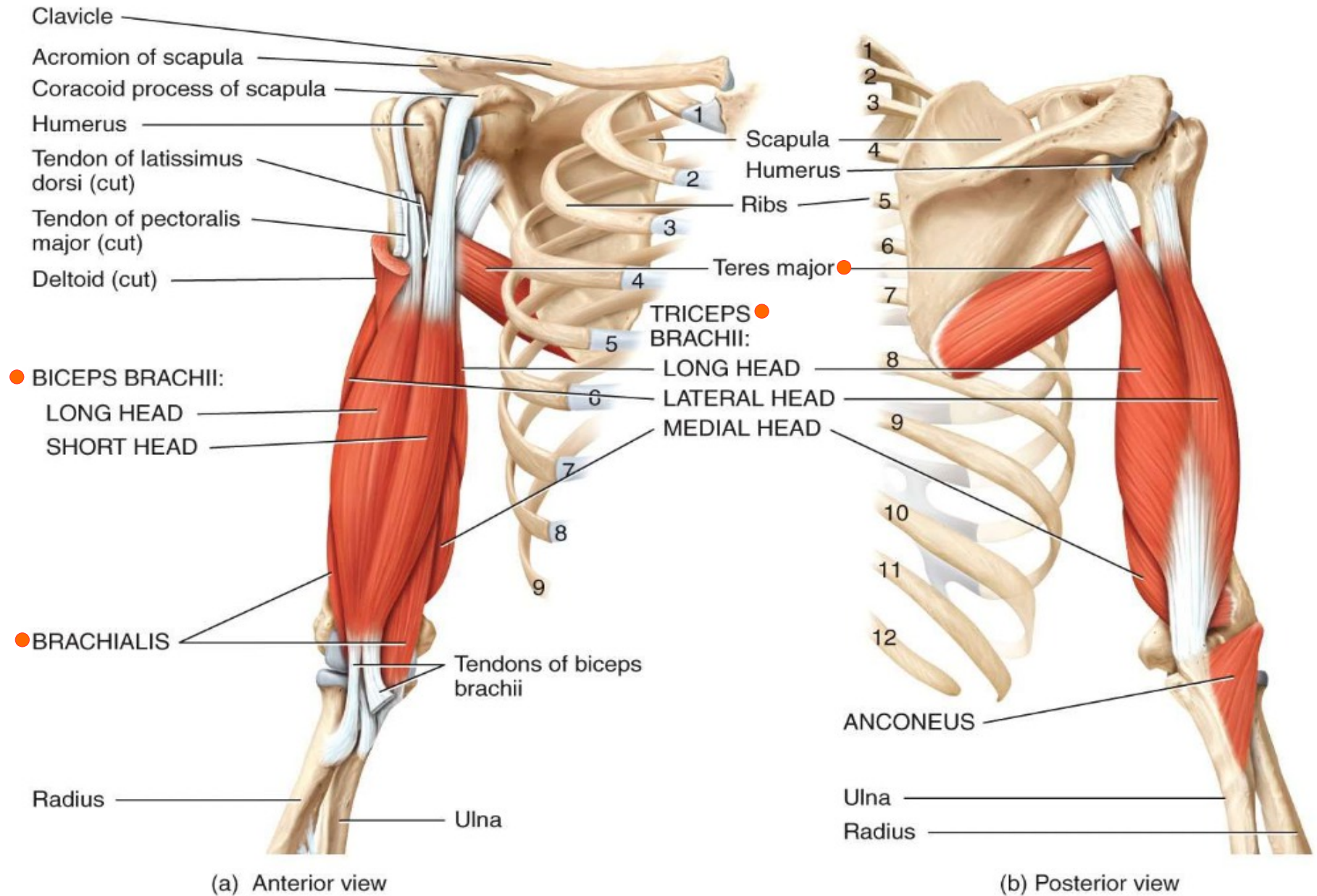

# Muscles of the Upper Limb



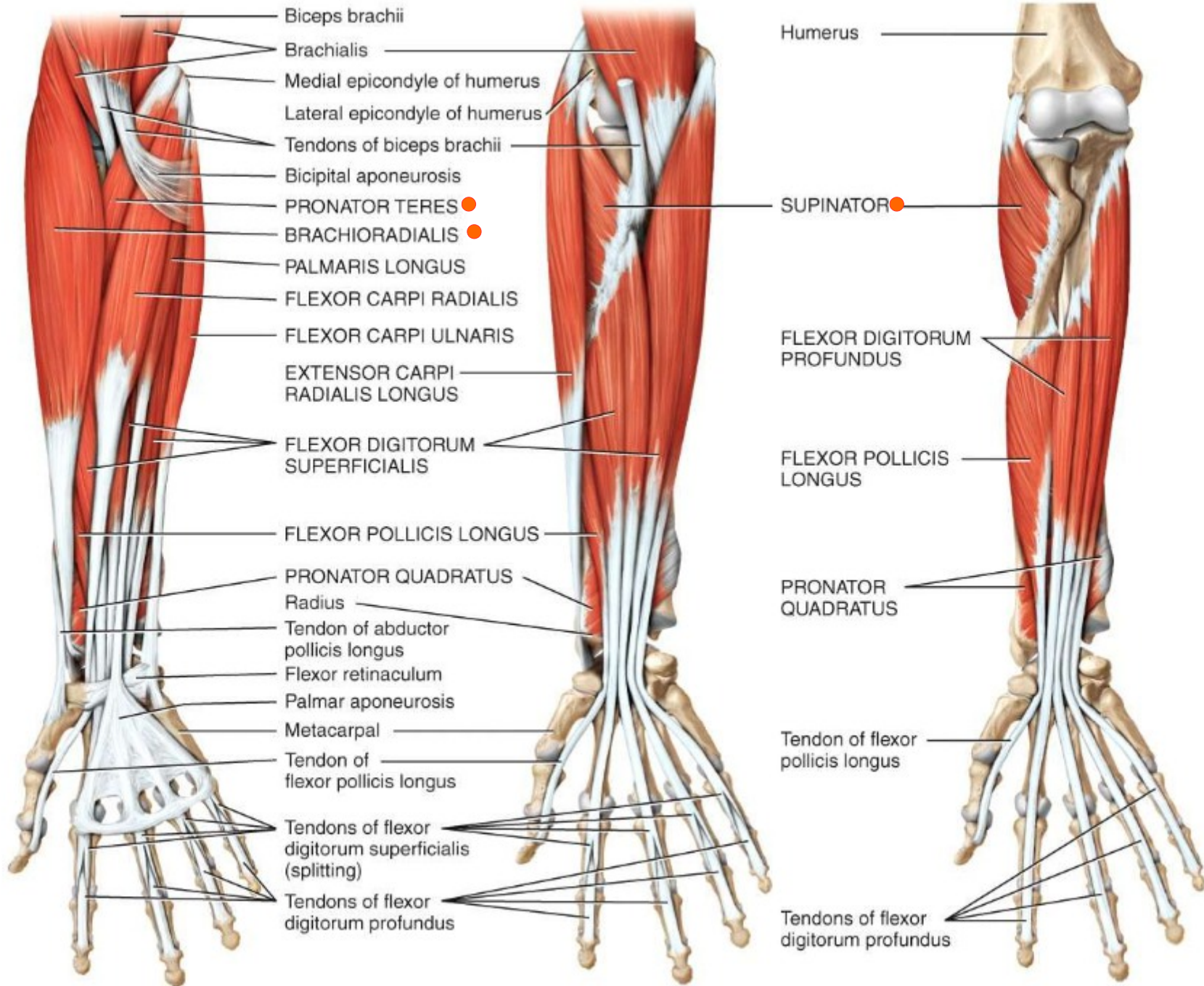

(a) Anterior superficial view

(b) Anterior intermediate view

(c) Anterior deep view

# Muscles of the Upper Limb

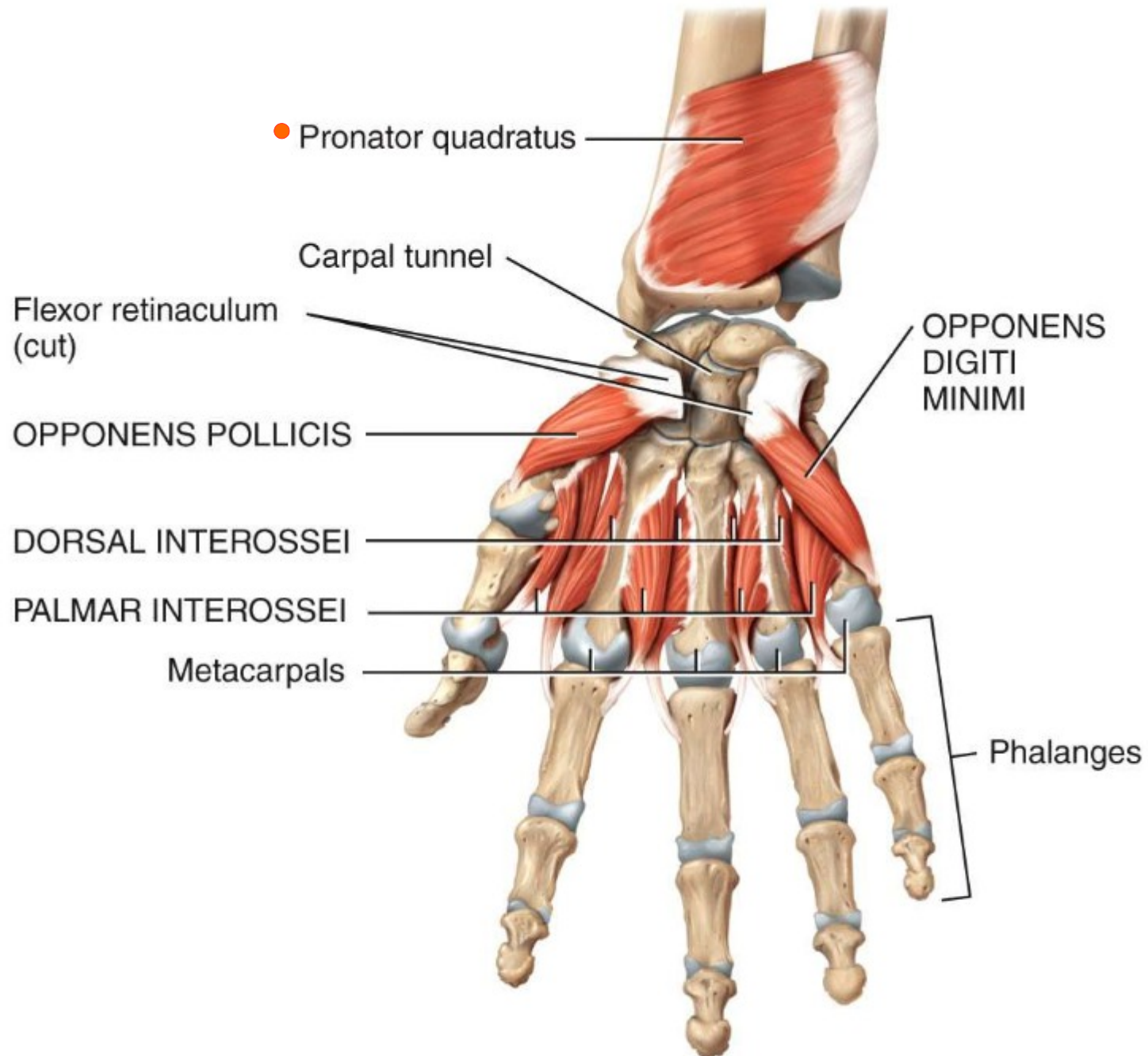

(c) Anterior deep view

# Muscles of the Abdomen

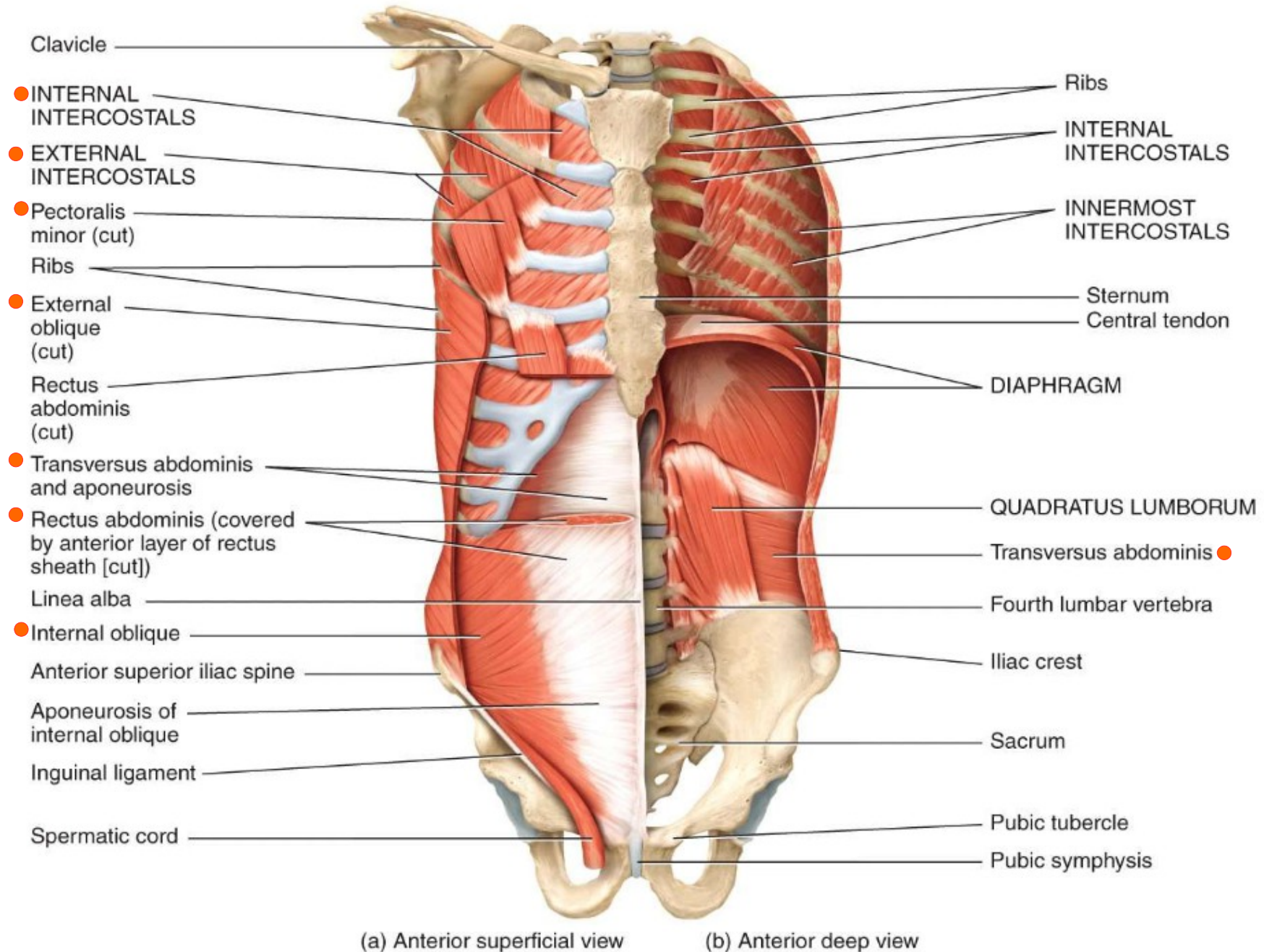

# Muscles of the Abdomen





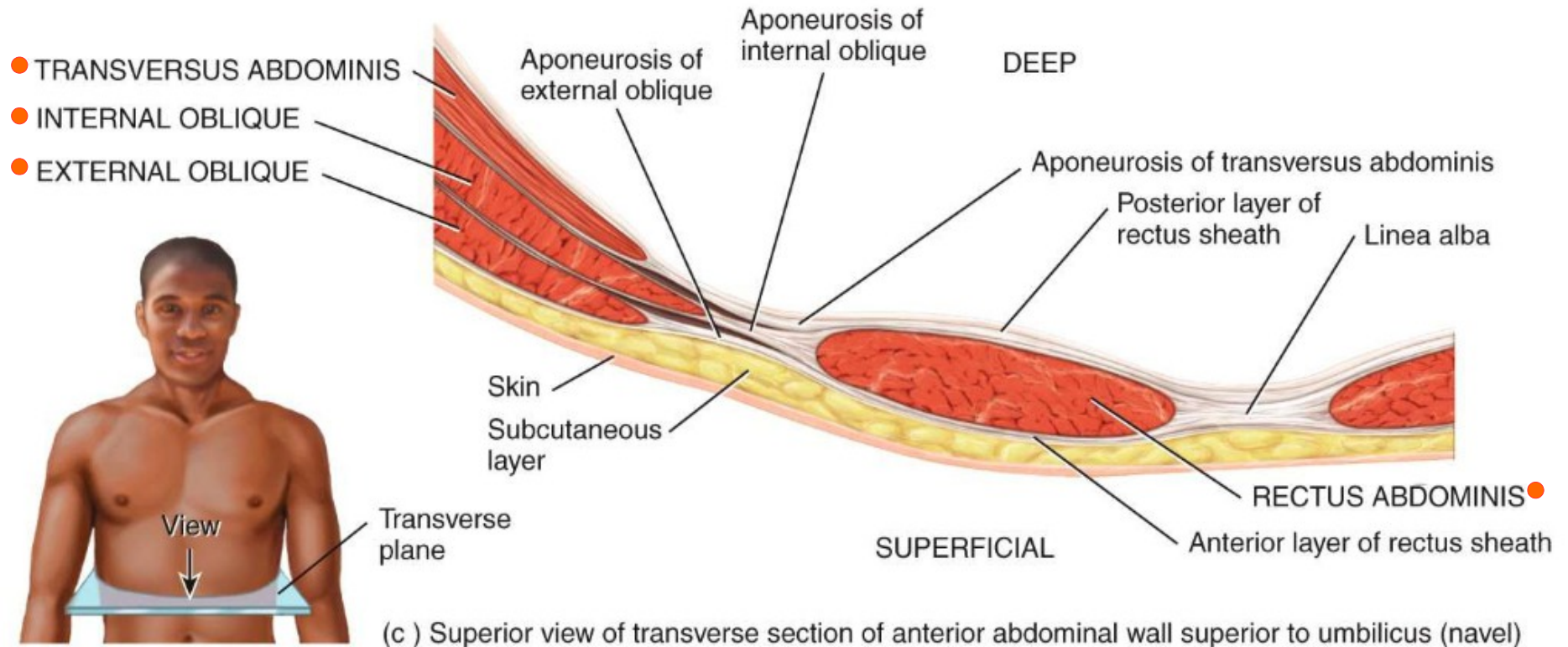

# Muscles of the Pelvis, Buttocks, and Lower Limb



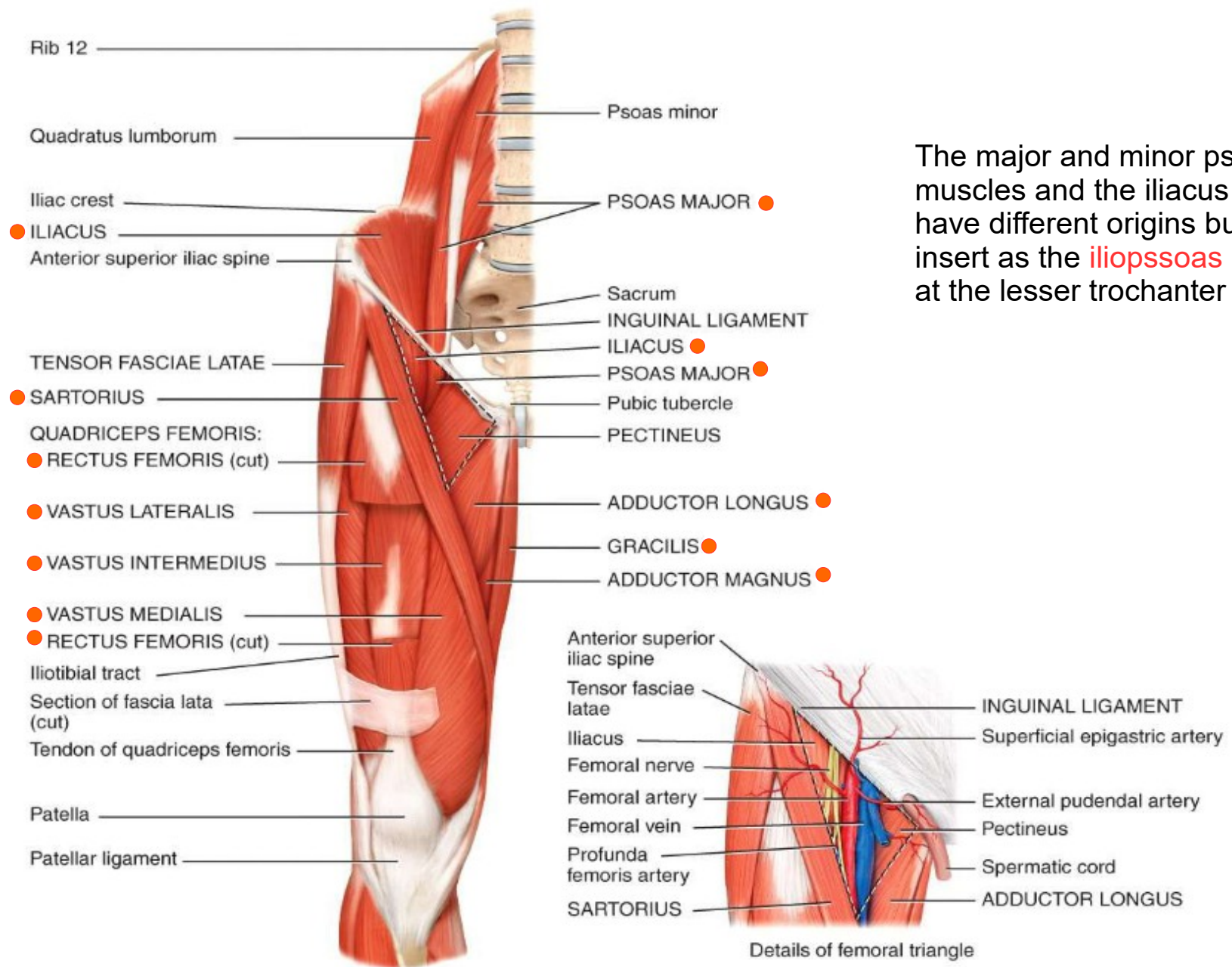

The major and minor psoas muscles and the iliacus muscle have different origins but both insert as the **iliopsoas muscle** at the lesser trochanter

(a) Anterior superficial view (the femoral triangle is indicated by a dashed line)

# Muscles of the Pelvis, Buttocks, and Lower Limb

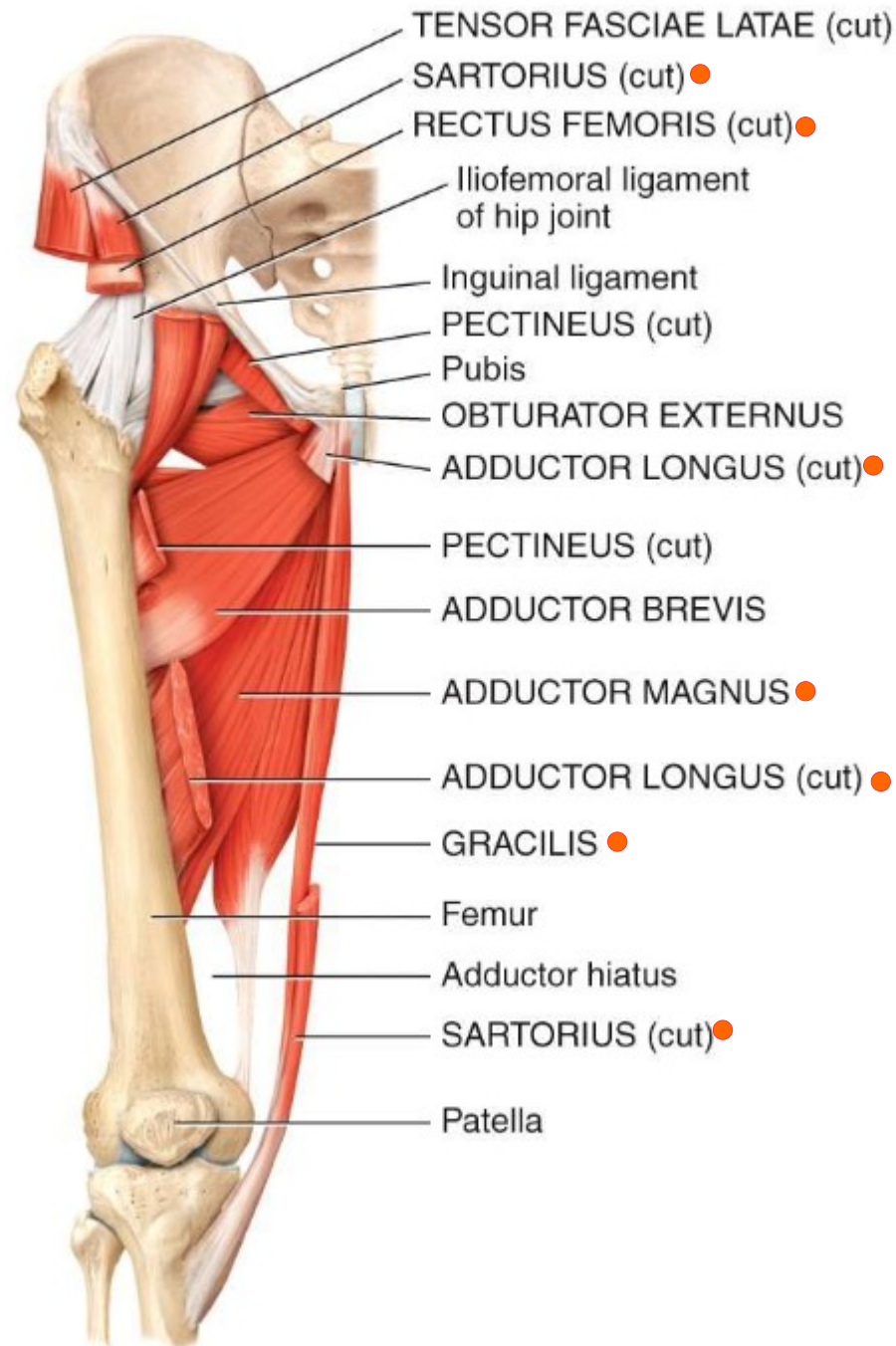

# Muscles of the Pelvis, Buttocks, and Lower Limb



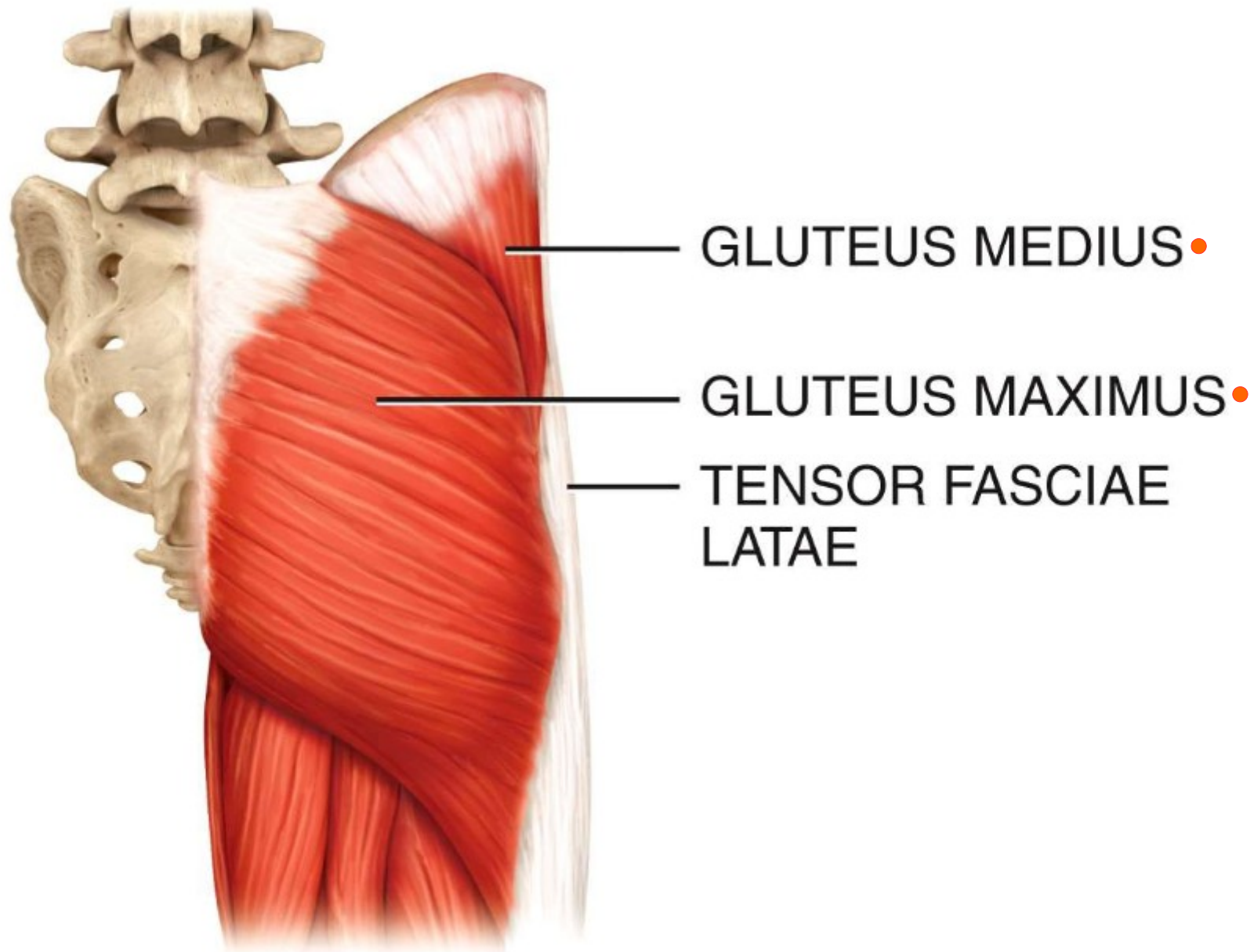

# Muscles of the Pelvis, Buttocks, and Lower Limb



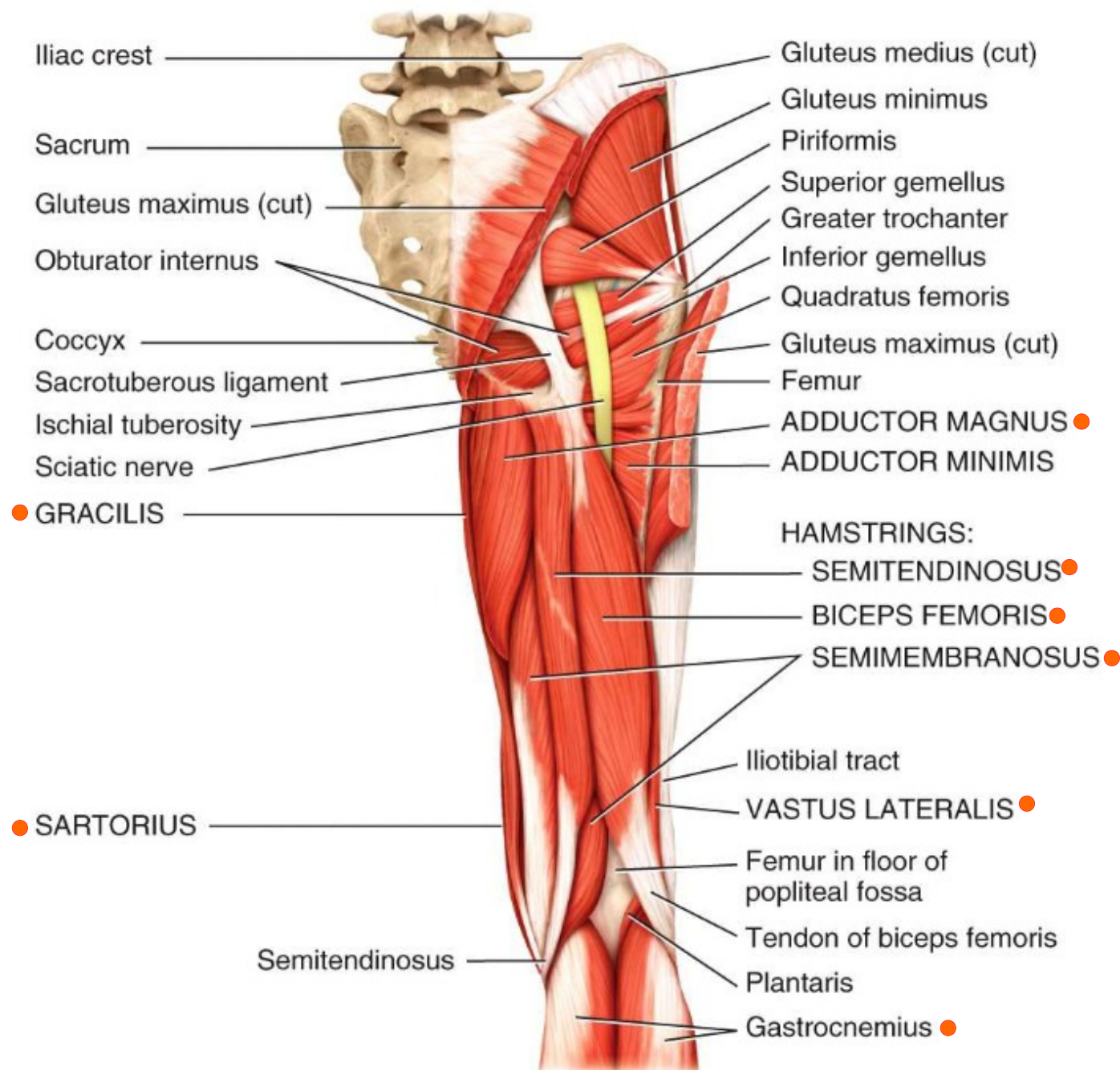

(d) Posterior superficial view of thigh and deep view of gluteal region

# Muscles of the Pelvis, Buttocks, and Lower Limb



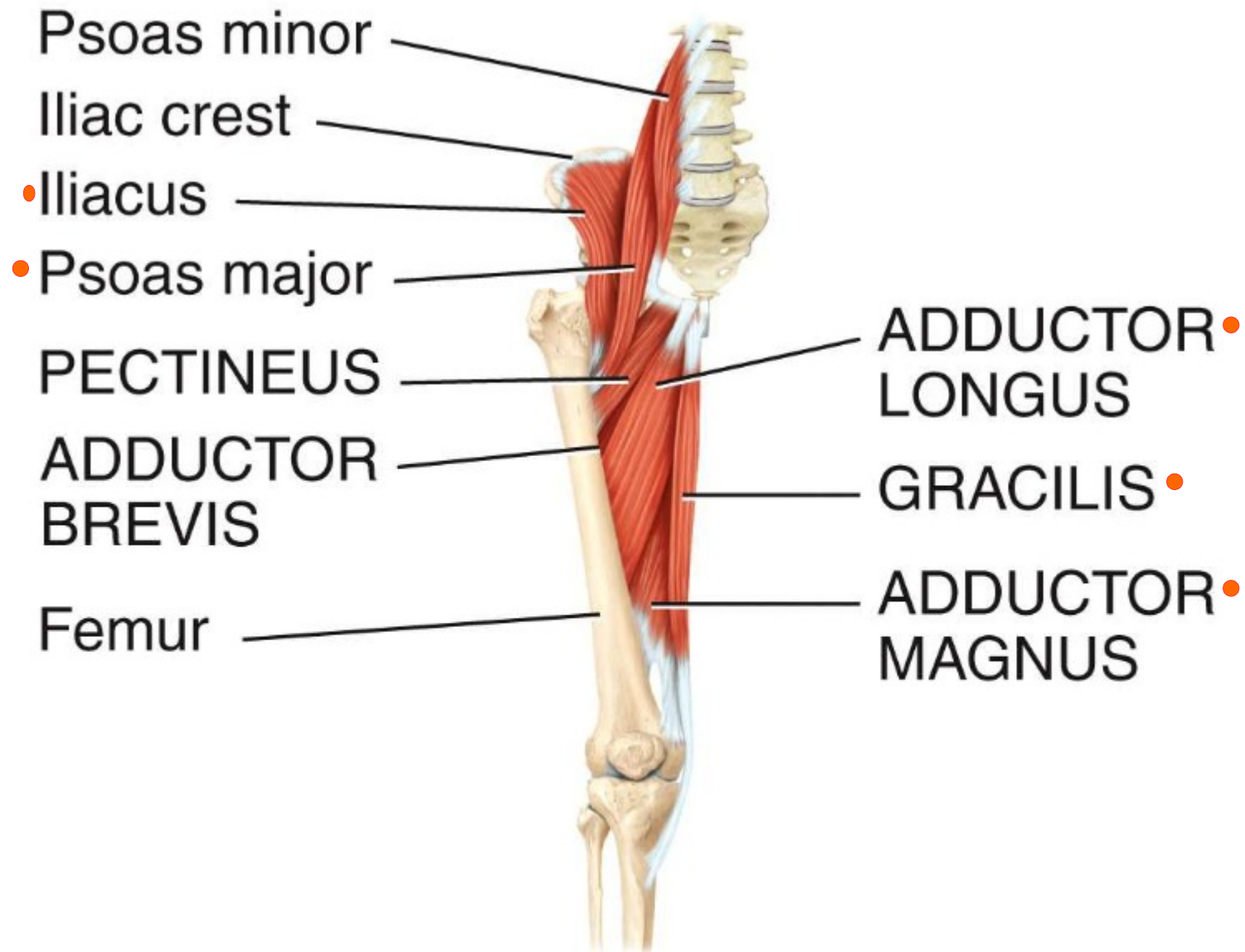

Anterior deep view  
(e) Isolated muscles

# Muscles of the Pelvis, Buttocks, and Lower Limb

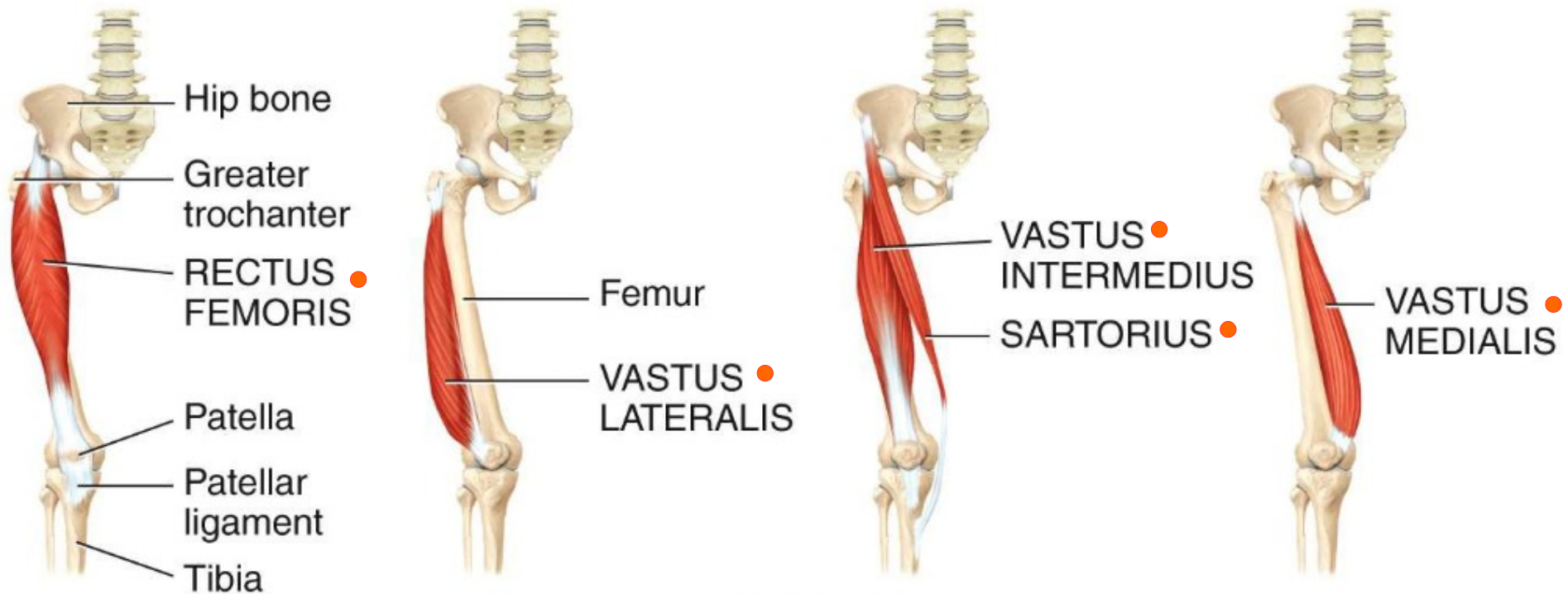

Anterior views

(e) Isolated muscles

# Muscles of the Pelvis, Buttocks, and Lower Limb



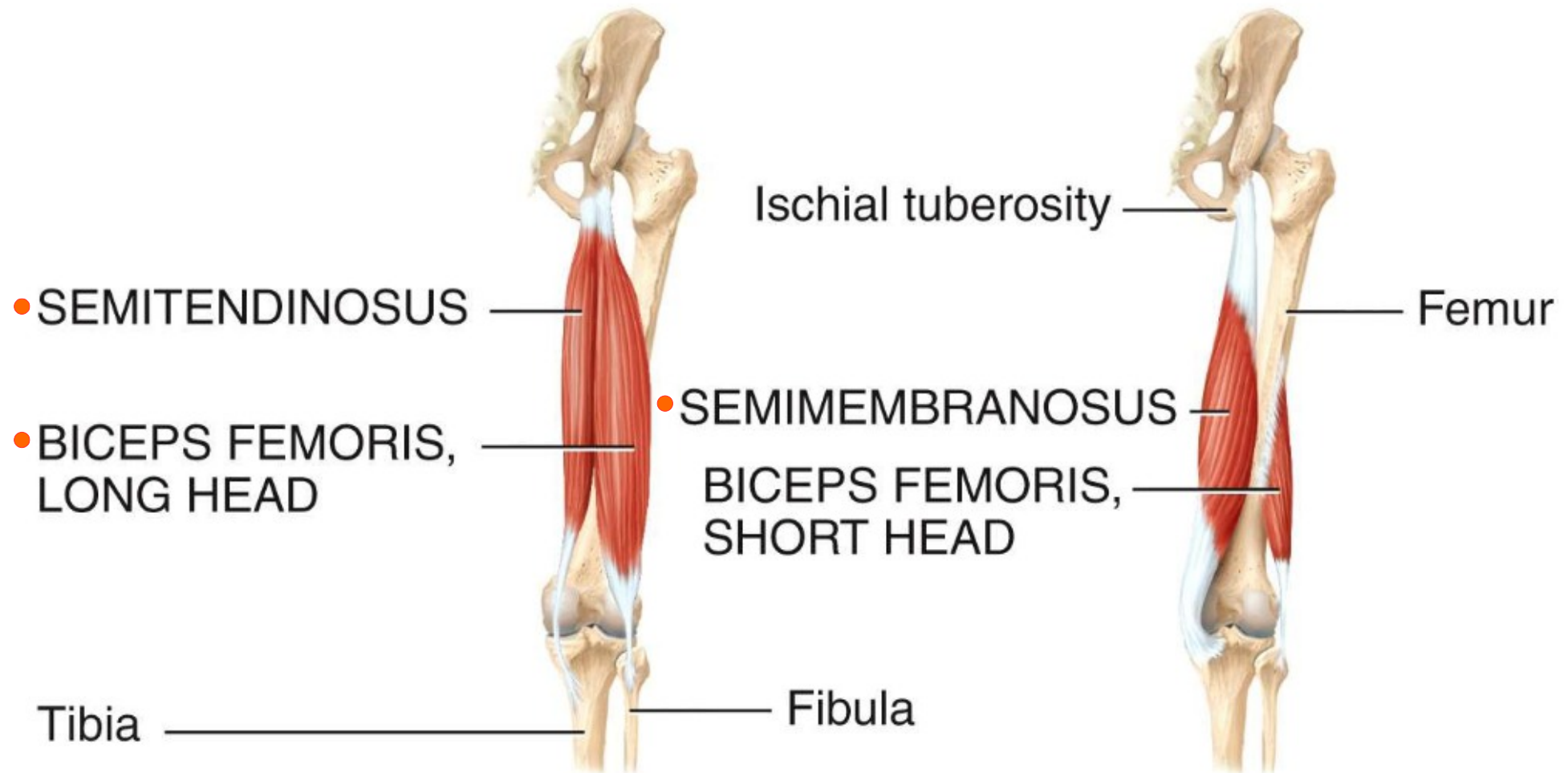

Posterior deep views  
(e) Isolated muscles

# Muscles of the Pelvis, Buttocks, and Lower Limb



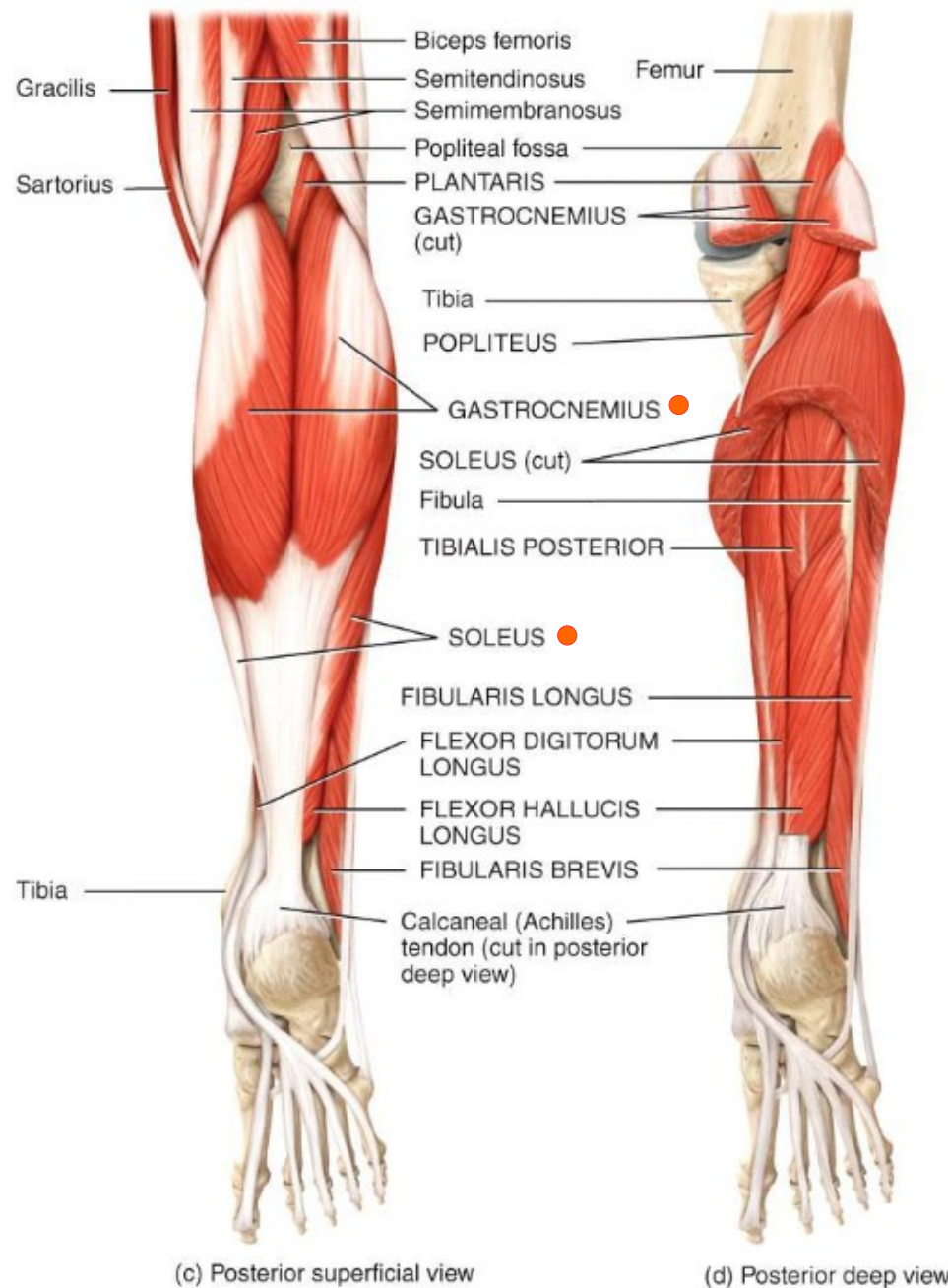

# Muscles of the Pelvis, Buttocks, and Lower Limb

